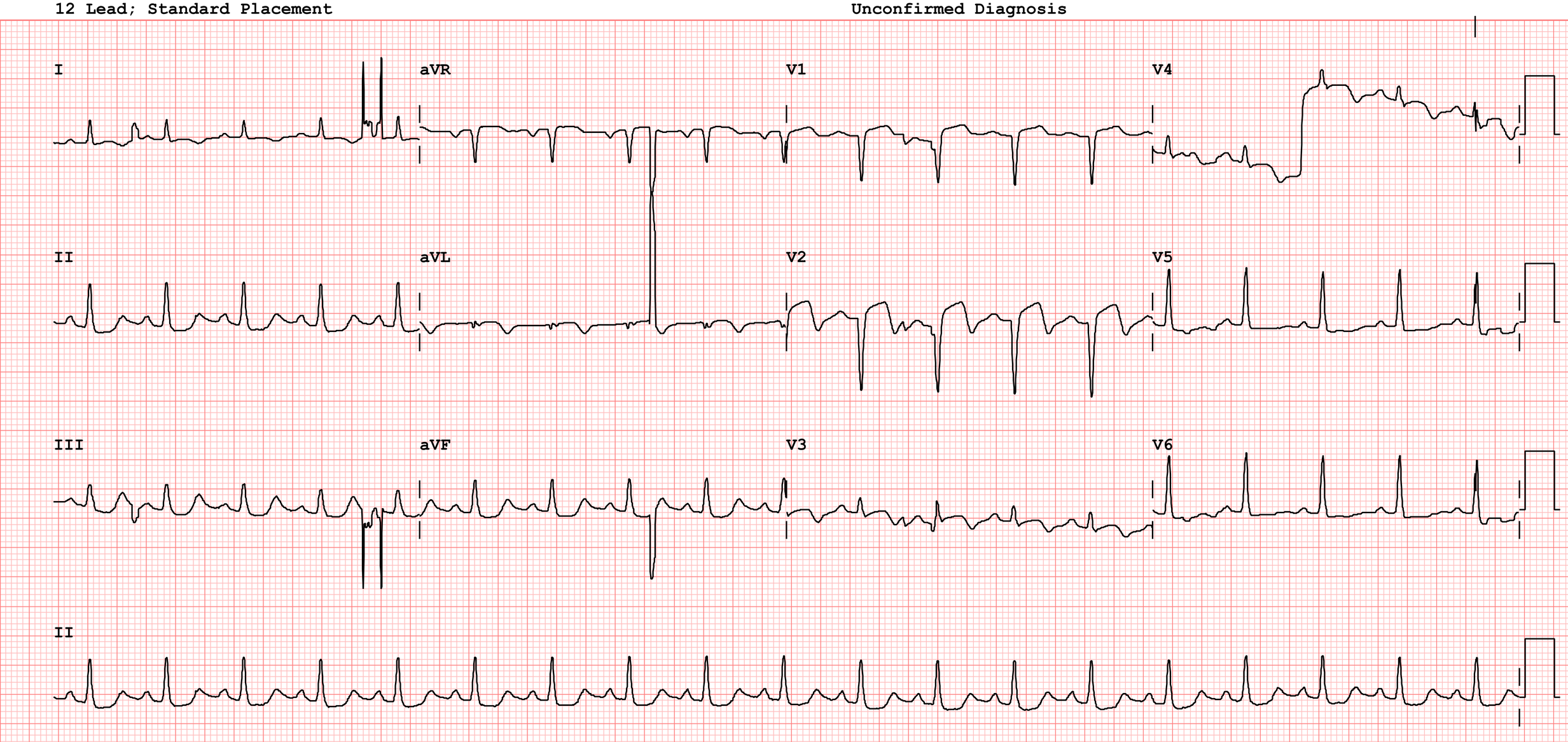
KANUGULA KOMURAIAH 13/11/2021 13:02:00

63 Years Male SRINIVASA HEART CENTRE,HNK,WGL.

Rate	118	. SINUS TACHYCARDIA.....rate> 99
RR	508	. VENTRICULAR PREMATURE COMPLEX.....V complex w/ short R-R interval
PR	174	. ABERRANT CONDUCTION OF SV COMPLEX(ES).....aberrant shape, PR 80-220
QRSD	78	. PROBABLE ANTEROSEPTAL INFARCT, RECENT.....Q, ST>0.15mV, T neg, V1-V2
QT	329	. LATERAL LEADS ARE ALSO INVOLVED.....lat Q or ST-T abnormalities
QTcB	462	. BASELINE WANDER IN LEAD(S) V3,V4
QTcF	412	
--AXIS--		
P	79	
QRS	70
T	118

- ABNORMAL ECG -

12 Lead; Standard Placement Unconfirmed Diagnosis



Device: Speed: 25 mm/sec Limb: 10 mm/mV Chest: 10.0 mm/mV F 60~ 0.15-150 Hz 100B CL P?